

What Every Radiologist Should Know about Endoscopic Retrograde Cholangiopancreatography: A Pictorial Review

Logan Bisset, MD; Nhan Nguyen, MD; Henry Hefler, MD; Sarah Long, BS; Jeremy B. Nguyen, MD, MS; Mandy C. Weidenhaft, MD; Cynthia W. Hanemann, MD; James Vu, MD

(red arrow

NTRODUCTION

Endoscopic retrograde cholangiopancreatography (ERCP) a procedure that uses endoscopy and most commonly fluoroscopy to prima treat and also to diagnose disease processes associated with the biliary ar ancreatic ductal system. With its dependence on real-time image guidance, i ings the inherent risk of radiation exposure to patients. Therefore, it is crucia t radiologists be P, which will be aware of the technique, indications, and complications of EI discussed in this poster presentation.

ERCP TECHNIOUE (CONT)

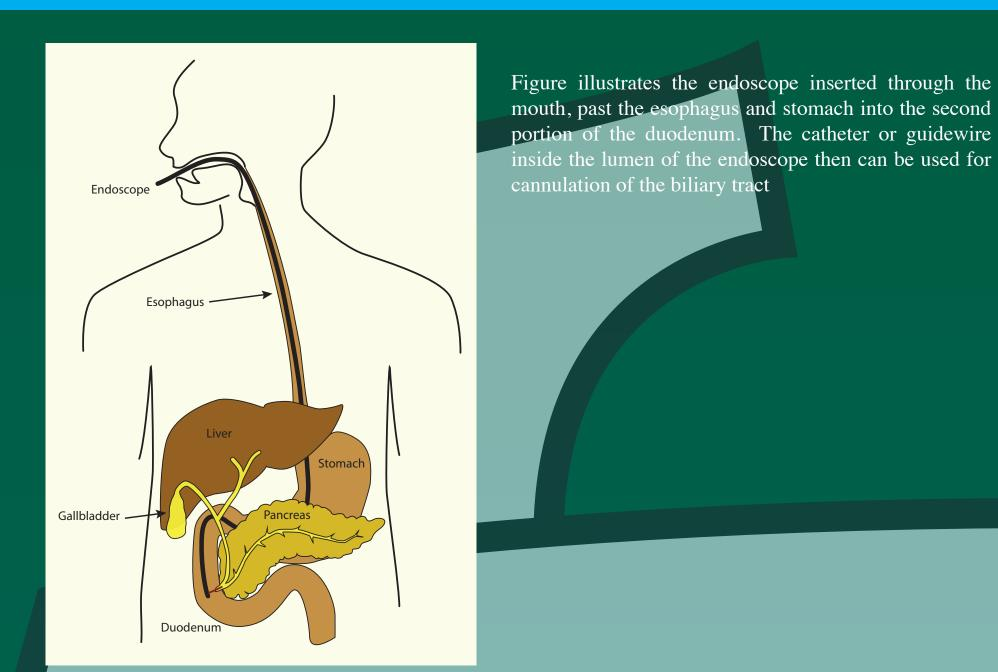

CASE 2: CAROLI DISEASE

Caroli disease is a congenital disorder characterized by multifocal, segmental dilatation of large intrahepatic bile ducts. Pathogenesis not completely understood but likely due to arrest or derangement in remodeling of ductal plate. Inheritance is typically autosomal recessive. The condition is usually associated with renal cystic disease of varying severity. There are two variants, Caroli disease is the less common form and is characterized by bile duct ectasia without other apparent hepatic abnormalities. The more common variant is Caroli syndrome in which bile duct dilatation is associated with congenital hepatic fibrosis. The diagnosis of Caroli disease and Caroli syndrome is established by imaging studies that demonstrate bile duct ectasia and irregular, cystic dilatic n of the large proximal intrahepatic bile ducts with a normal common bile duct. Treatment is largely supportive, although biliary decompression and surgery is warranted for select

CASE 4: PANCREATIC ADENOCARCINOMA

cinoma is a malignant tumor derived from ductal epithelia. Pancreatic aden Pancreatic carc is the fourth leading cause of cancer-related death in the United States ancreatic ductal adenocarcinoma representing 90% of all Individuals 60-70 years of age are most commonly affected. pancreatic neopl Typical present includes pain, jaundice and weight loss. Unfortunately, the te in the disease course resulting in a poor prognosis. Surgical presentation is o otentially curative treatment with five year survival rates of resection is the 25-30% for nod ative and 10% for node-positive disease. Best initial workup includes multip **CEC**T, mulitphase MR + MRCP, or EUS/ERCP to determine potential resection

LINICAL INDICATION

According to the American Society of Gastrointestinal Endoscopy (ASGE), indications for ERCP include:

- Jaundice thought to be the result of biliary obstruction
- Clinical and biochemical or imaging data suggestive of p -creatic or biliary tract disease
- Signs or symptoms suggesting pancreatic malignancy v n direct imaging results are equivocal or normal
- Pancreatitis of unknown etiology
- Preoperative evaluation of chronic pancreatitis or pancre pseudocyst
- Sphincter of Oddi manometry
- Endoscopic sphincterotomy
- Stent placement across benign or malignant strictures, fist ae, postoperative bile leak, or large common bile duct stones
- Balloon dilatation of ductal strictures
- Nasobiliary drain placement
- Pseudocyst drainage in appropriate cases
- Tissue sampling from pancreatic or bile ducts
- Pancreatic therapeutics
- Access to the bile duct to recover migrated stents, facilitate combined endoscopic-radiologic procedures, investigate (and

ERCP is not indicated when abdominal pain does not specificated ndicate biliary or pancreatic disease and MRCP and EUS are safe alternative d ostic procedures, in gallbladder disease without signs of biliary obstruction, o evaluate proven pancreatic malignancy with no anticipated change in course

EVALUATION OF PATIENT

COMPLICATIONS

ne most common specific complications of ERCP include: Pancreatitis: Pancreatitis is the most common serious complication; rates of post-ERCP pancreatitis are roughly 3.5%.

- Hemorrhage (most commonly related to sphincterotomy)
- Perforation of viscus
- olangitis and cholecystitis. • Infection including cho
- Cardiopulmonary complications such as aspiration, arrhythmia, and hypoxemia

RADIATION SAFETY ASPECT OF ERCP

Real-time image guidance for ERCP is most commonly provided by fluoro oscopy. on injury is low, deterministic effects (includi Although the risk radiati g skin on) and stochastic effects (increased risk of can burns and cataract for ¬m cer) are possible. Therefore appropriate education in radiation protection is necess sary to avoid unnecessary exposure to patients and personnel. Here are a list of guidelines designed to reduce radiation on exposure:

• Limiting fluoroscopy time is the most direct dose reduction tech ever be activated unless the operator is looking Fluoroscopy should n image display.

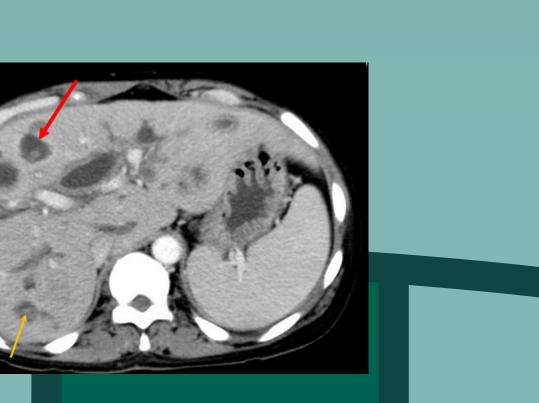

portal radicles (yellow arrow)

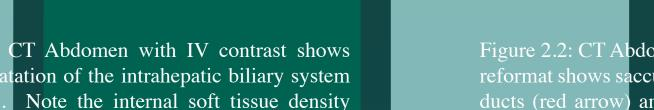

Figure 2.2: CT Abdomen with IV c ntrast in corona reformat shows saccular dilatation of th ducts (red arrow) and borderline size common bile duct (yellow arrow

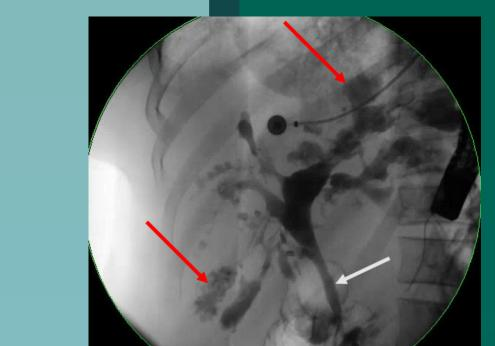

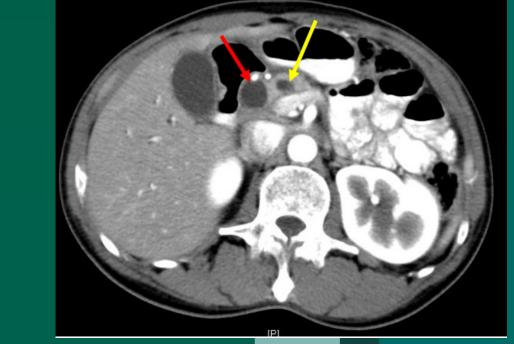

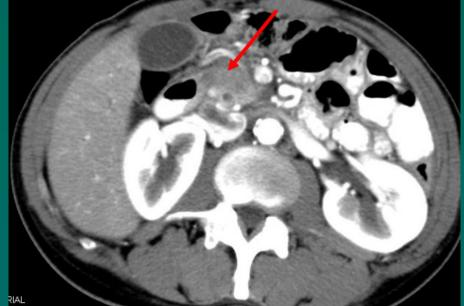

Figure 4.1: CT Abdom oral contrast n bile duct shows dilatation of duct (yellow (red arrow) and main e duct'' sign arrow), compatible with

Figure 4.2: CT image shows an ill-defined hypo-enhancing mass within the pancreatic head (red arrow). The mass was proven to be pancreatic carcinoma by surgical resection

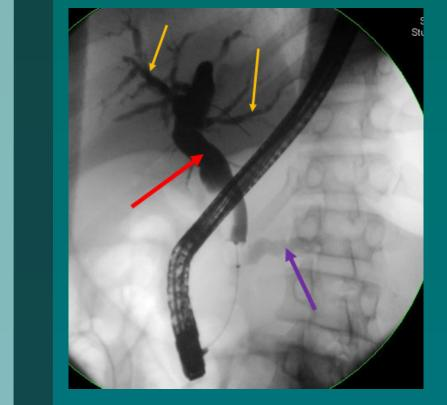

Figure 4.3: ERCP image shows diffuse intrahepatic ductal dilatation (yellow arrow) and common bile duct dilatation (red arrow). Diffuse dilatation of the main pancreatic duct is also seen (purple arrow). The image was acquired with balloon occlusion past the point of stricture in order to obtain adequate sion of the biliary system

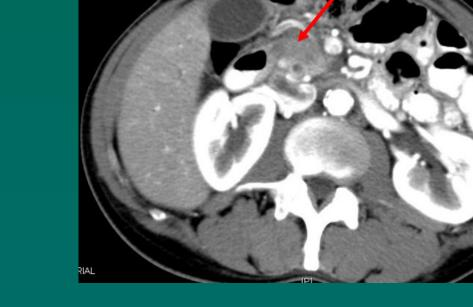

- History and physical examination
- Laboratory testing: Chemistry panel, coagulation panel, c t radiograph, and pregnancy test when appropriate, and ECG
- Review of imaging studies

PERI-OPERATIVE PATIENT PREPARATION

- Informed consent
- Patient must be NPO for at least 6-8 hours
- Periprocedural antibiotics is recommended for the following clinical scenarios:
- o Predicted incomplete biliary drainage (e.g., Klatski amor or primary sclerosing cholangitis)
- o Actual incomplete biliary drainage
- o Immunosuppression, particularly post liver transplan
- o Communicating pancreatic pseudocyst
- o Transenteric pseudocyst drainage
- Anticoagulants should be held while other medications may y be taken with a sip of water per normal routine.
- Patients on insulin will need proper dose adjustment to reflect duration of time without meals.

ERCP TECHNIQUE

- Prior to initiating the procedure sedation medication (usually moderate) will be given.
- The patient is then typically placed in either prone or left lateral decul position and may be adjusted throughout the procedure to facilitate passage

- Low dose rate fluoroscopy modes should be used whenever possible.
- fluoroscopy mode with a low frame rate is generally the best selection for dose reduction.
- The location of the patient relative to the x-ray tube and image receptor also affects radiation dose levels. Therefore providers should place the patient as far away as possible from x-ray tube and as close as possible to image receptor.
- Use the collimator to include only the area of interest.
- Use magnification modes sparingly, since increase in magnification on will increase the dose rate.
- Always monitor patient's cumulative radiation dose during ERCP and record in patient medical record.

PAPILLARY MUCINOUS NEOPLASM (IPMN)

Intraductal papillary mucinous neoplasm (IPMN) is defined as an intr ductal proliferation of mucin-producing neoplastic cells arranged in papillary forn ons. Duct dilatation is the key macroscopic feature of IPMN; however, this can vary significantly, depending on the degree of mucin production and papilla tumor formation. IPMN is considered a cystic tumor of the pancreas. The etiology is unknown. At the time of diagnosis, it may be benign, with or without dysplasia, or frankly malignant with an invasive carcinoma. Tumors arising from the main pancreatic duct are termed main-duct IPMNs, those involving the branch ducts, branch-duct IPMNs. In general, small branch-duct IPMNs are benign, particularly in asymptomatic patients, and can be safely followed. In contrast, main-duct tumors should be surgically resected and examined carefully for an invasive component. CECT or MR should be used as initial noninvasive modalities to assess for malignant characteristics. If high risk features are detected, subsequent EUS/ERCP should be performed with cyst aspiration

nows saccular dilatation of the d arrow). The common bile duct d the main pancreatic duct (green (yellow arrow) arrow) are

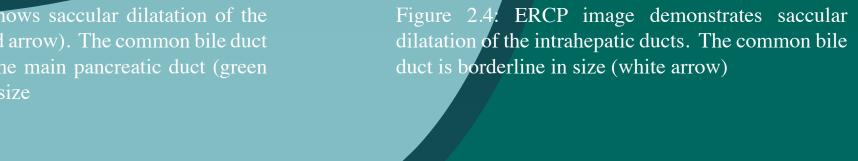

CASE 3: CHOLEDOCHOLITHIASIS

Choledocholithiasis refers to the presence of gallstones within the common bile duct. It has been estimated that 5 to 20 percent of patients with gallstones will have choledocholithiasis at the time of cholecystectomy, with the incidence increasing e. Symptoms associated with choledocholithiasis include right upper with quadrant or epigastric pain, nausea, and vomiting. The pain is often more prolonged than is seen with typical biliary colic. Complications of choledocholithiasis include acute pancreatitis and acute cholangitis. Patients with chronic disease are believed to increase the risk of cholangiocarcinoma. Transabdominal imaging is first-line imaging modality. Patients at high risk for having common bile duct stones and with intact gallbladder generally proceed to ERCP which is the "gold standard" for diagnosis and therapeutic with stone removal.

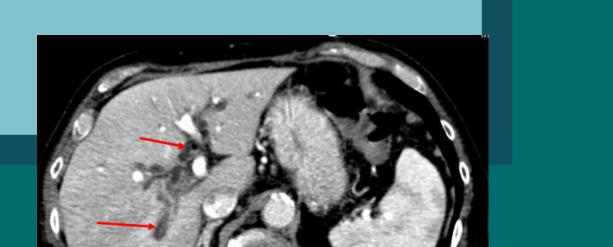

TAKE-HOME POINTS

• ERCP is no primarily therapeutic procedure for the management of disorders pancreatic-

- Critical que ng the strength of the indication for ERCP is the first step in planning for rocedure
- must be properly trained in ERCP • The endosco
- imaging studies is often helpful in planning the case • Review of o
- The risk for cally relevant bleeding at ERCP is almost entirely derived e of endoscopic sphincterotomy from perform
- fects of ERCP include: Pancreatitis, hemorrhage, perforation, • Major advers ecystitis, and stent-related adverse event cholangitis, o
- st should be aware of radiation dose effects on the patient and • The endosco personnel working in the fluoroscopic suite

REFERENCES

• ASGE Sta

GA, Evan

KM, Ma

of GI er

• ASGE

of Practice Committee, Early DS, Ben-Menachem T, Decker nelli RD, Fisher DA, Fukami N, Hwang JH, Jain R, Jue TL, Khan I, Maple JT, Sharaf RS, Dominitz JA, Cash BD. Appropriate use Gastrointest Endosc. 2012 Jun;75(6):1127-31. rds of Practice Committee, Anderson MA, Fisher L, Jain R, Evans reni V, Ben-Menachem T, Cash BD, Decker GA, Early DS, Fanelli TDA, Fukami N, Hwang JH, Ikenberry SO, Jue TL, Khan KM, Krinsky pas PM, Maple JT, Sharaf RN, Shergill AK, Dominitz JA. Complications P. Gastrointest Endosc. 2012 Mar;75(3):467-73

N, Pages J, Mana F, et al. Patient and staff exposure during endoscopic trograde cholangiopancreatography. Brit J Radiol. 2002;75:435-443. Campbell N, Sparrow K, Fortier M, et al. Practical radiation safety and protection for the endoscopist during ERCP. Gastrointest Endosc. 2002;55:552-557. • Stecker MS, Balter S, Towbin RB. Guidelines for patient radiation dose man¬agement. J Vasc Interv Radiol. 2009;30:S263-S273 • Masci E, Toti G, Mariani A, et al. Complications of diagnostic and therapeutic ERCP: a prospective multicenter study. Am J Gastroenterol. 2001;96:417-423.

- of the endoscope.
- Next the endoscopist must decide which type of endoscope to use. For ERCP the most commonly used endoscope is the duodenoscope which has a side viewing capability that facilitates visualization within the more vertically oriented 2nd portion of the duodenum.
- Within the duodenum the major and minor papilla need to be identified to determine the best technique for ductal cannulation as well as extent of sphincterotomy if one is to be performed. If the papilla are not readily identified a number of endoscopic maneuvers as well as glucagon (decreases duodenal motility) maybe used to facilitate identification.
- To achieve access to and throughout the biliary/pancreatic ductal system a number of options are available to the endoscopist including cannulation devices, guidewires, and sphinctertomes (used to incise sphincter).
- Following cannulation of the ducts, contrast (usually non-ionic low osmolarity) is administered under fluoroscopy. If obstruction/stricture is encountered then stone retrieval devices, balloon dilation, stents, and/or drains may be used. Tissue and fluid sampling may also be performed when concerned for neoplastic or infectious process.

A myriad of difficulties are often encountered from passage of the endoscope, cannulation of the ampulla and ultimately therapeutic intervention. In addition, variability in patient anatomy must be anticipated. Prior gastrointestinal surgical history is of great significance and must be obtained to help guide appropriate technique and facilitate procedural success.

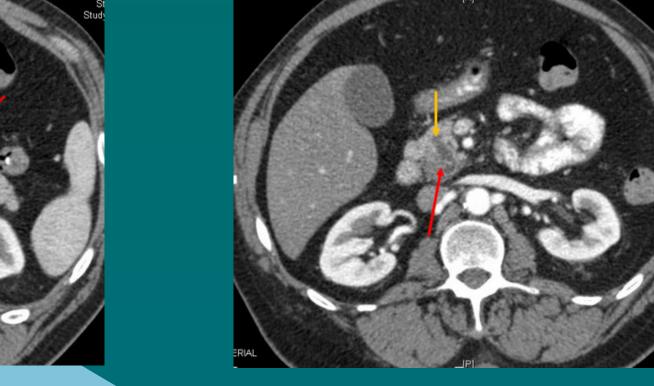

Figure 1.2: CT Abdomen with IV contrast reveals

dilated main pancreatic duct within the pancreatic read/uncinated process (yellow arrow). There is

an ill-defined cystic lesion in close vicinity (red

Figure 1.1: CT Abdomen with IV and oral cont shows mild dilatation of the main pancreation (red arrow)

> Figure 1.3: ERCP image shows dilated main pancreatic duct (red arrow) and

> > focal dilatation of a side branch (yellow arrow)

Figure 3.1: CT Abdomen with IV contrast shows diffuse dilatation of the intrahepatic ducts

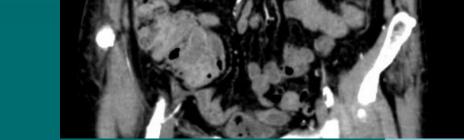

Figure 3.2: CT Abdomen with reformat shows diffuse dilatation duct (red arrow)

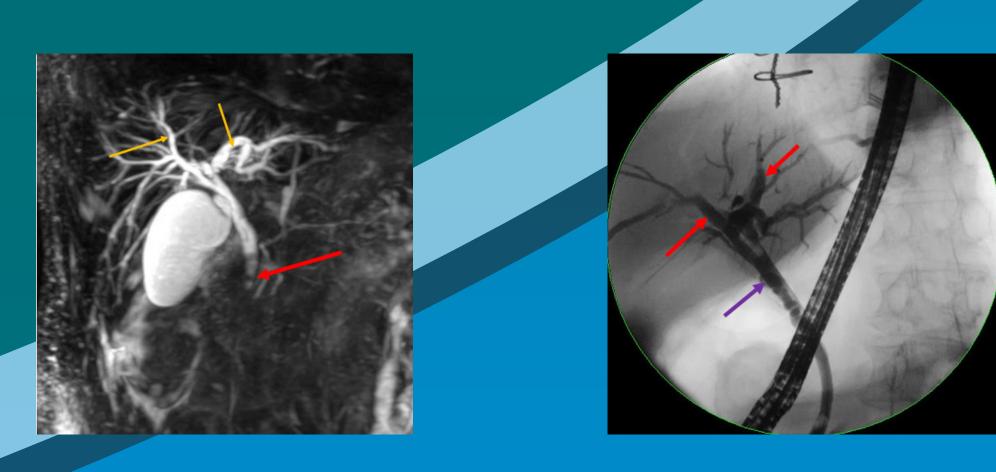

Figure 3.3: MRCPP image shows diffuse dilatation of the common bile duct with a small round signal void representing a stone (red arrow). Diffuse intrahepatic ductal dilatation is also noted (yellow arrow)

Figure 3.4: ERCP image shows diffuse intrahepatic ductal dilatation (red arrow) and common bile duct dilatation (purple arrow)

AUTHORS & AFFILIATIONS

Dr. Logan Bisset is a PGY-2 Resident in the Tulane University Department of Radiology. Dr. Nhan Nguyen is a PGY-2 Resident in Tulane University Department of Radiology. Dr. Henry Hefler is a physician in the Southeast Louisiana Veterans Healthcare System. Sarah Long, BS; is a fourth year medical student in Tulane University Department of Radiology. Dr. Jeremy B. Nguyen is Associate Professor at Tulane University Health Sciences Center in New Orleans, LA. Dr. Mandy Weidenhaft is Assistant Professor at Tulane University Health Sciences Center in New Orleans, LA. Dr. Cynthia W. Hanemann is interim Chairman of the Department of Radiology at Tulane University Health Sciences Center in New Orleans, LA. James Vu, BS. visiting fellow from Detroit, MI. Donald Olivares is the Digital Imaging Specialist and Graphic Designer for the Department of Radiology at the Tulane University Health Sciences Center in New Orleans, LA.